sacrum



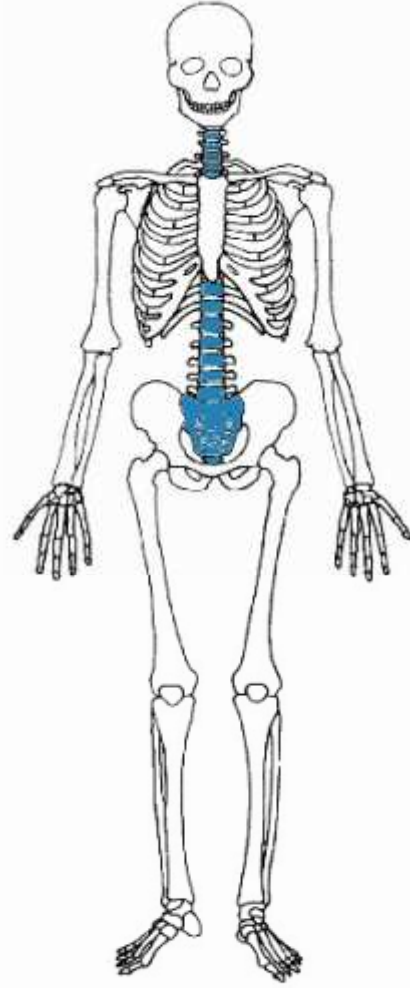

colonne vertébrale



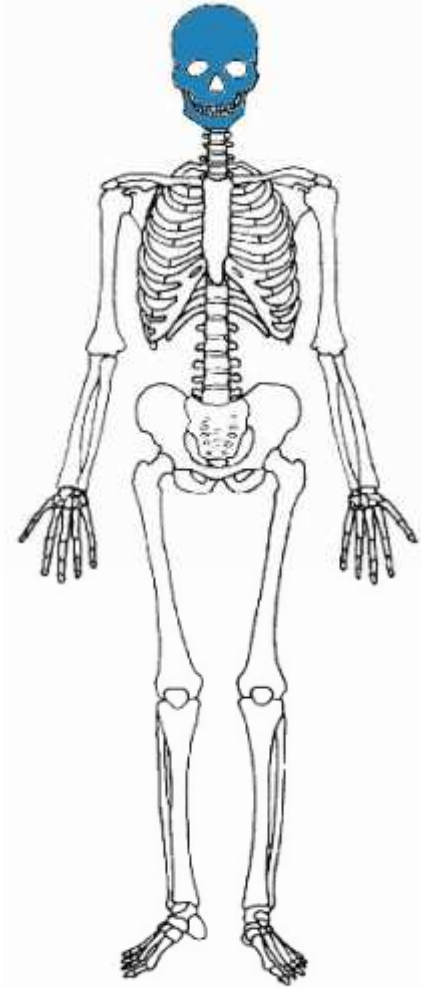

crâne



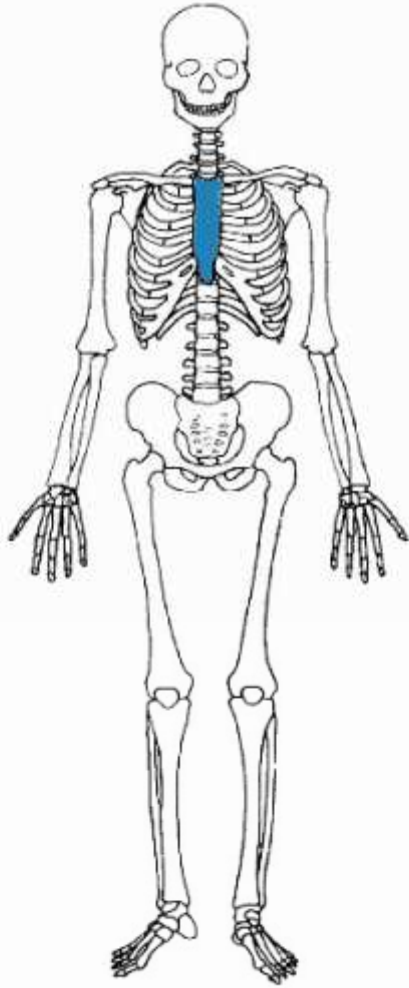

sternum



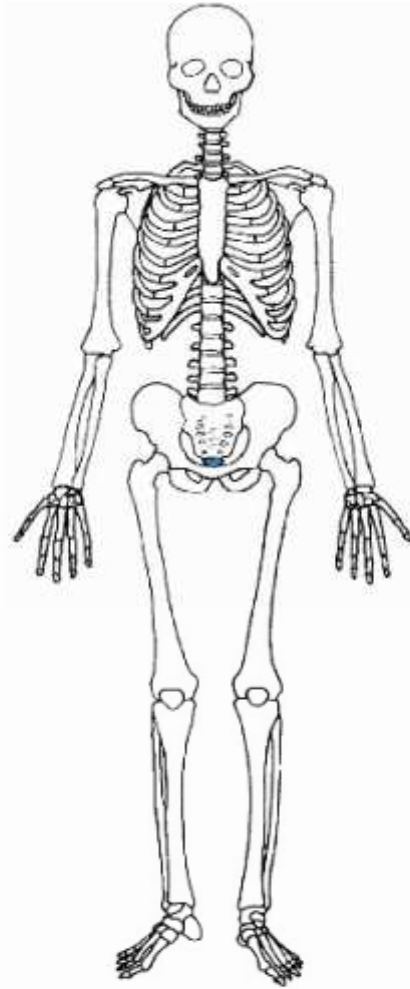

coccyx



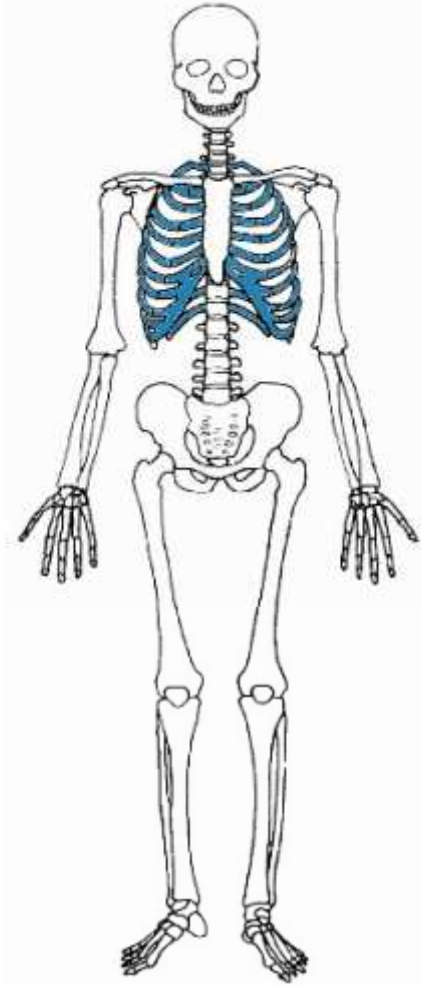

côtes



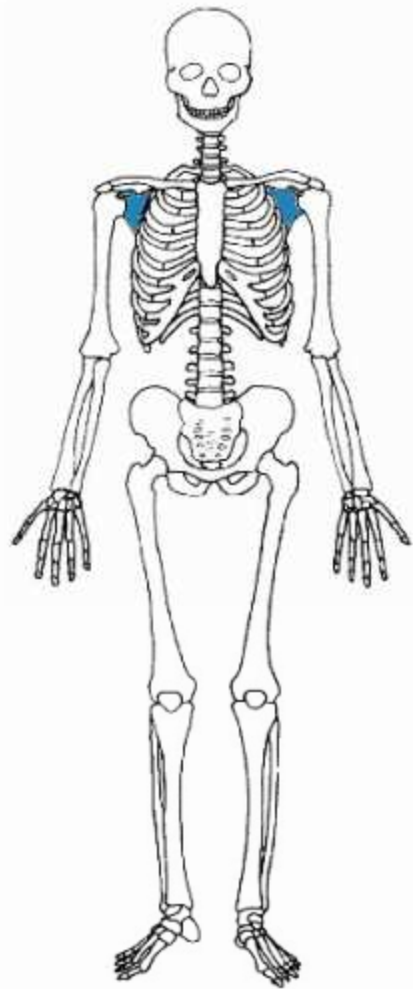

omoplate



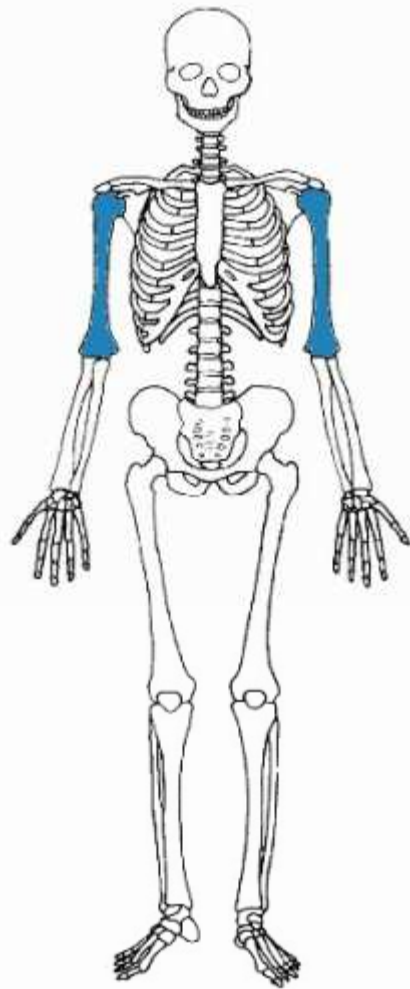

humérus



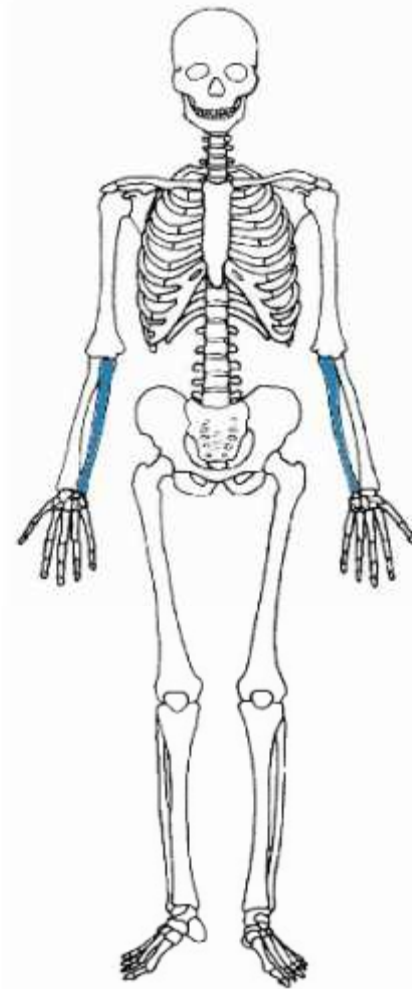

cubitus



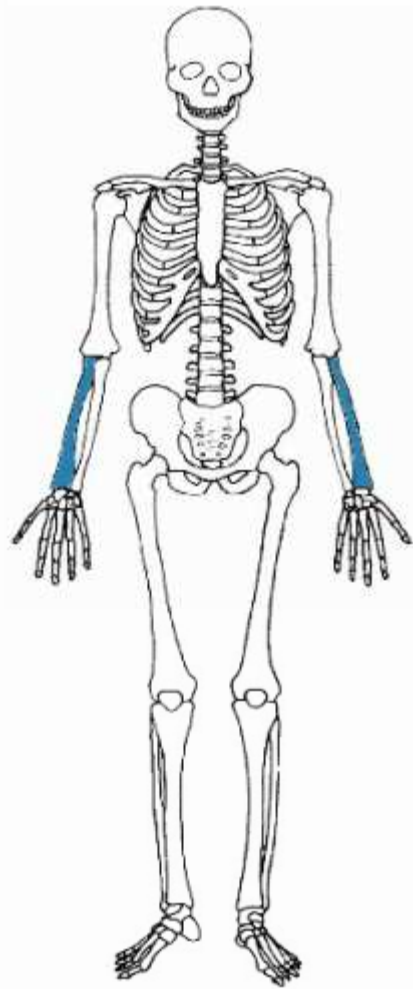

radius



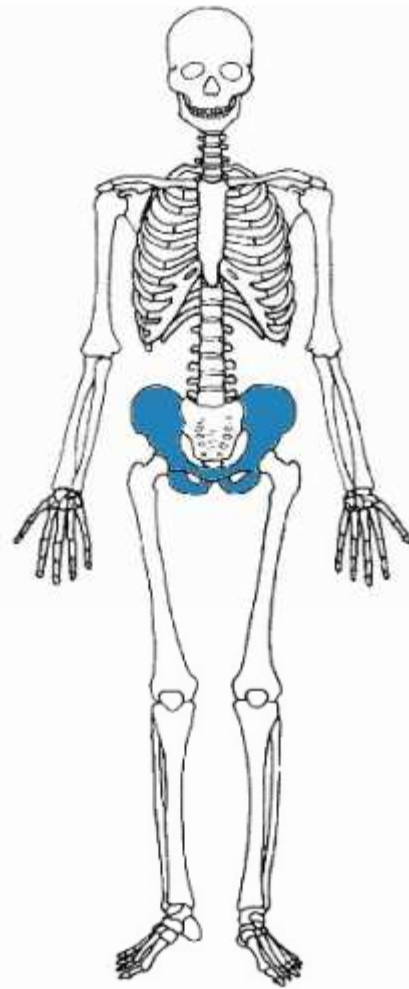

os iliaque



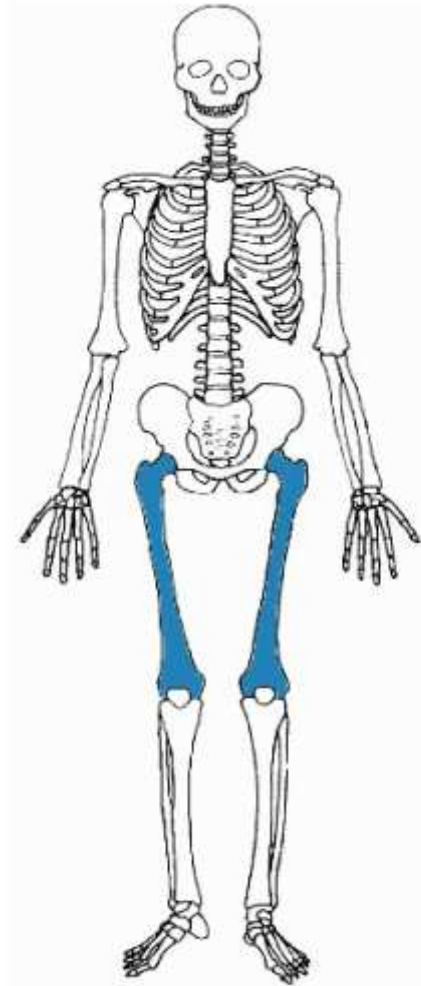

fémur



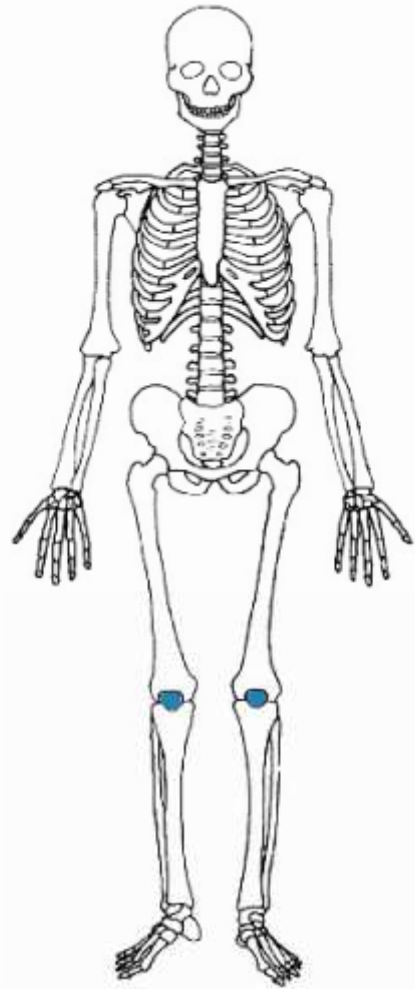

rotule

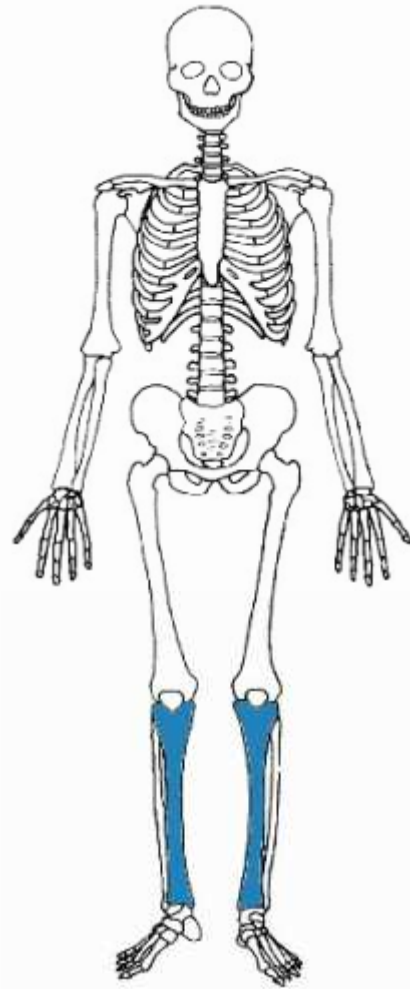

tibia

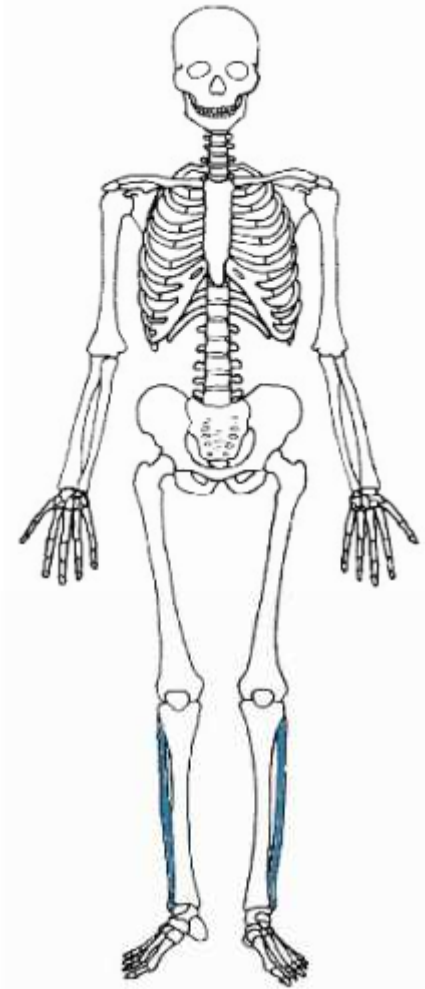

péroné

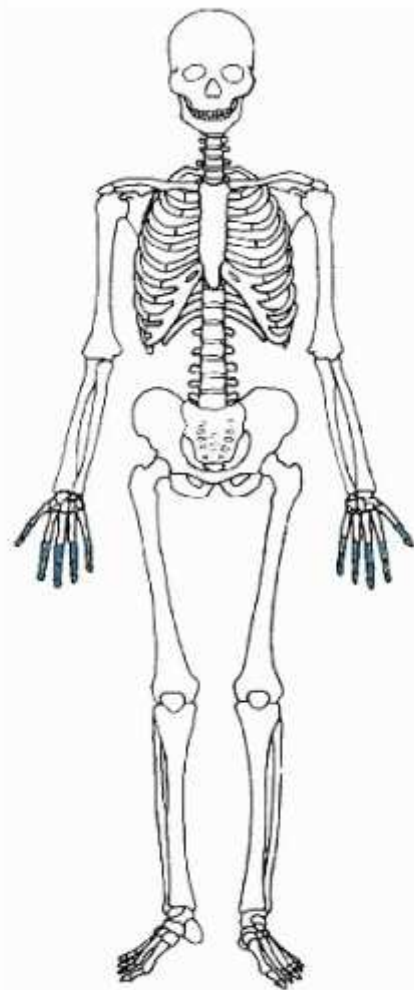

phalanges



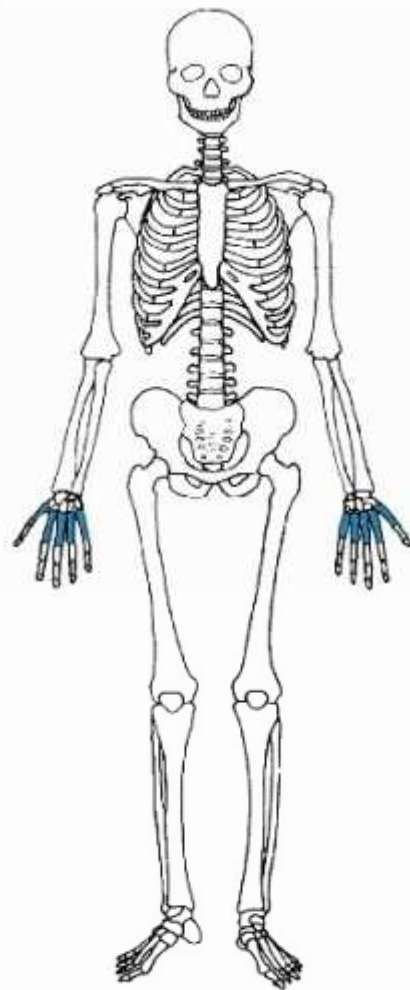

métacarpe



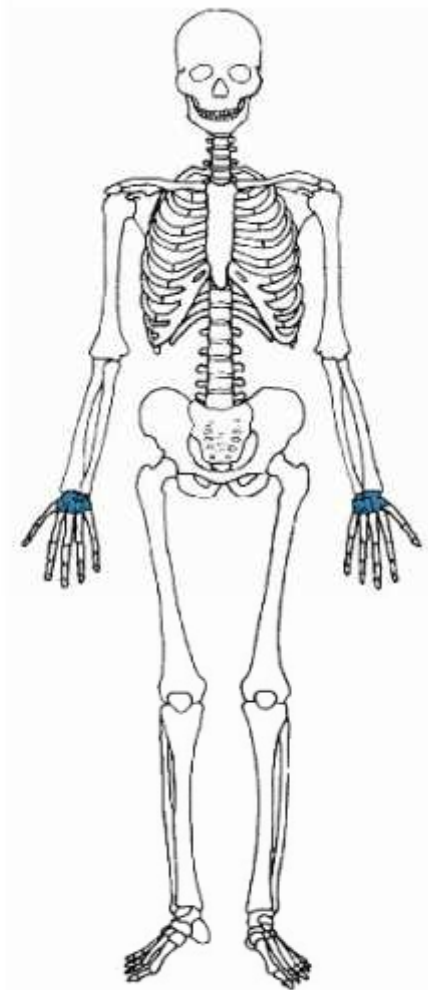

carpe



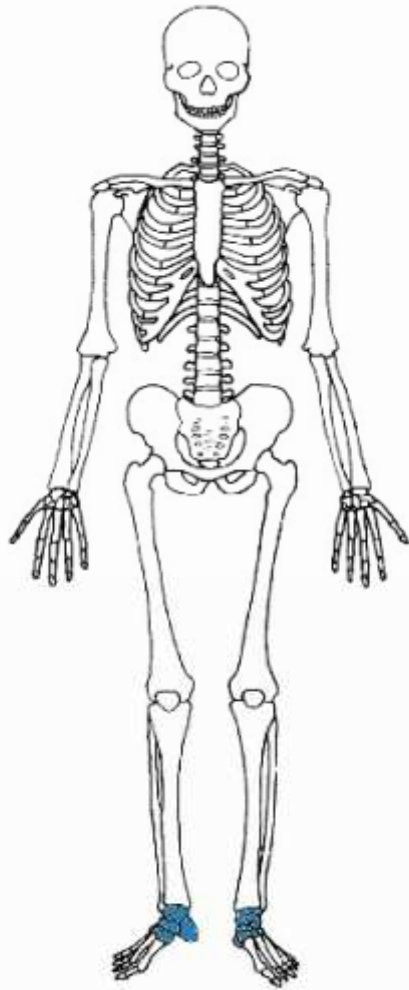

tarse



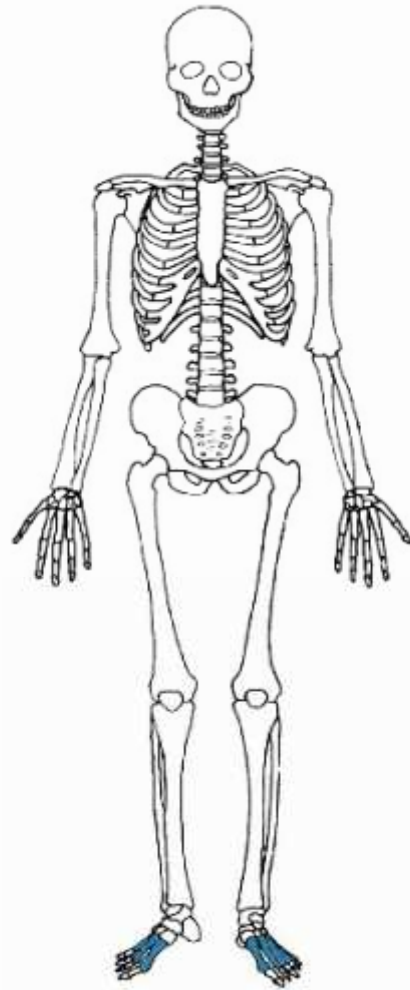

métatarses



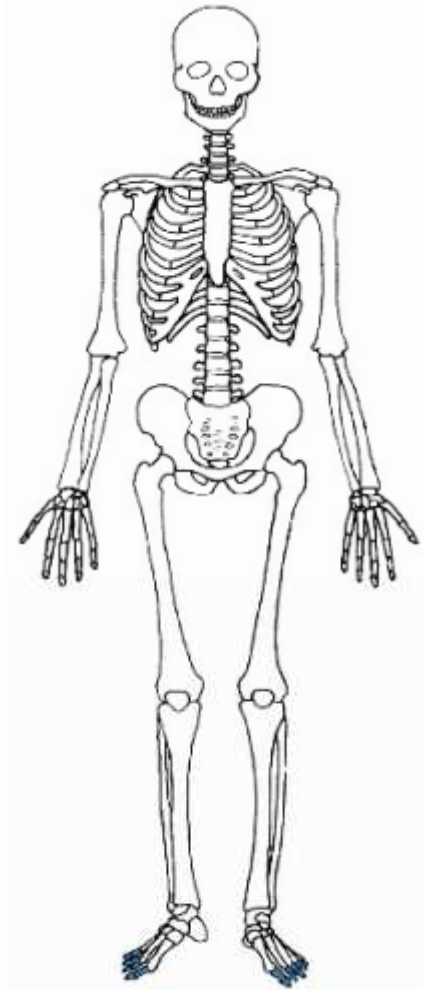

phalanges



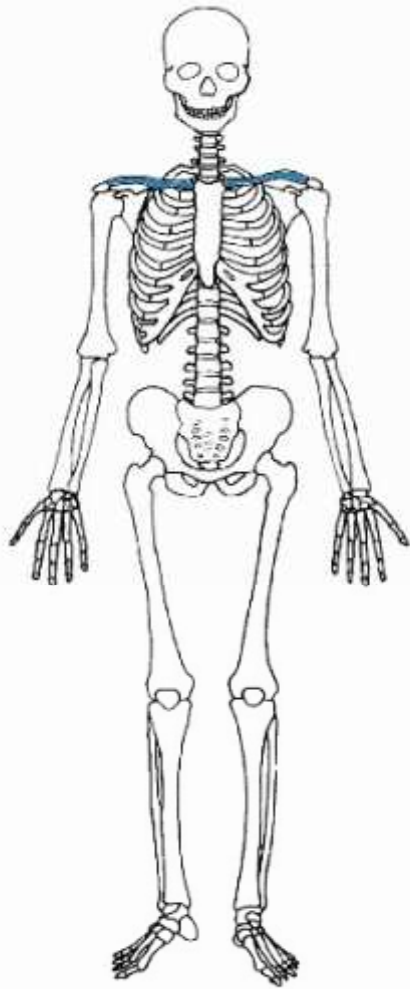

clavicule